SUDDALA SHIVALEELA 24/11/2020 11:23:42

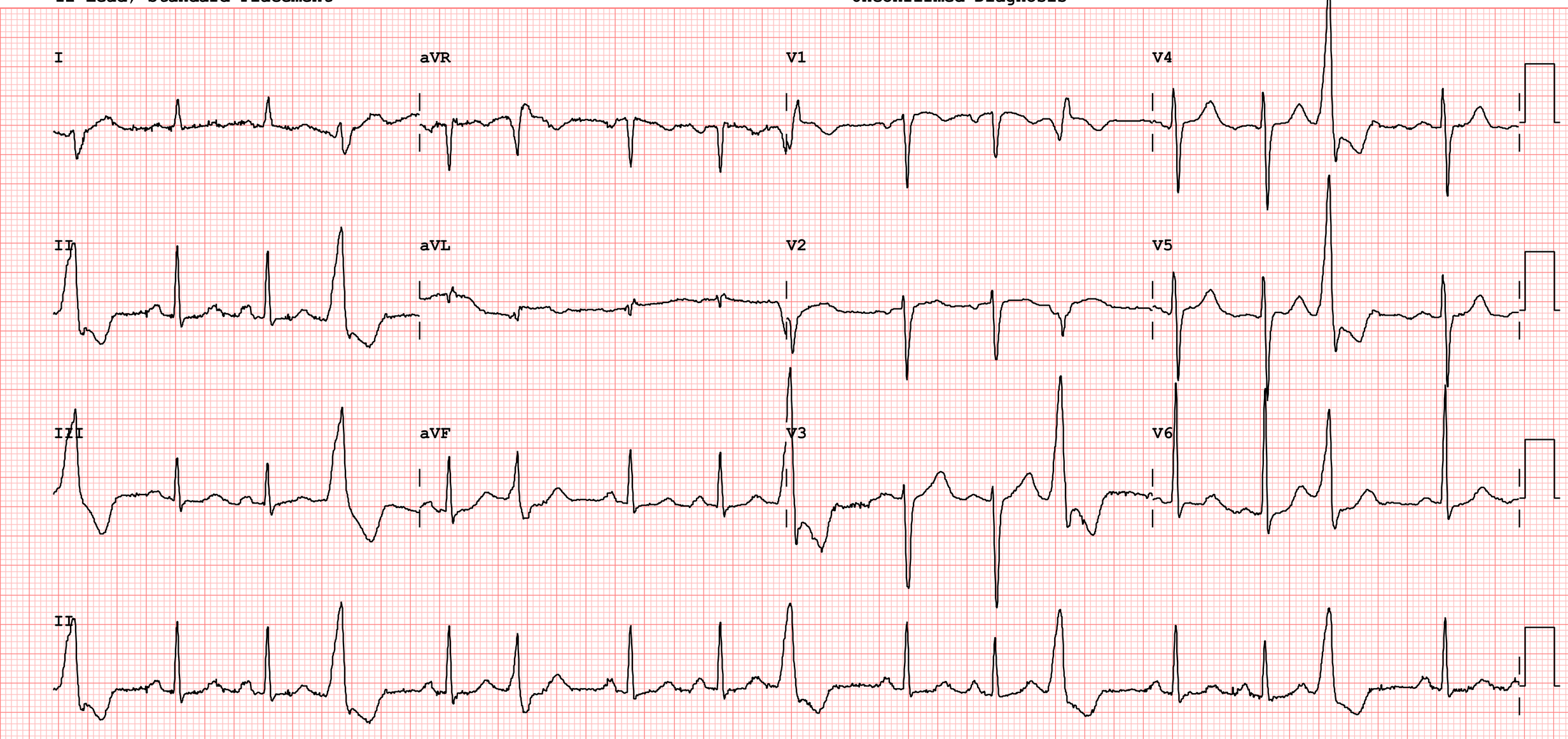
75 Years Female SRINIVASA HEART CENTRE,HNK,WGL.

Rate	84	. SINUS TACHYCARDIA	rate> 99
RR	714	. VENTRICULAR TRIGEMINY	trigeminy string>6 w/ V complexes
PR	169	. PROBABLE LEFT ATRIAL ENLARGEMENT	P >50mS, <-0.10mV V1
QRSD	106	. ANTERIOR INFARCT, POSSIBLY ACUTE	ST >0.15mV, upright T, V2-V5
QT	357		
QTcB	422		
QTcF	399		
--AXIS--			
P	75		
QRS	63		
T	62		

- ABNORMAL ECG -

>>> Acute MI <<<

12 Lead; Standard Placement Unconfirmed Diagnosis



Device: Speed: 25 mm/sec Limb: 10 mm/mV Chest: 10.0 mm/mV F 60~ 0.15-150 Hz 100B CL P?